Normal Heart



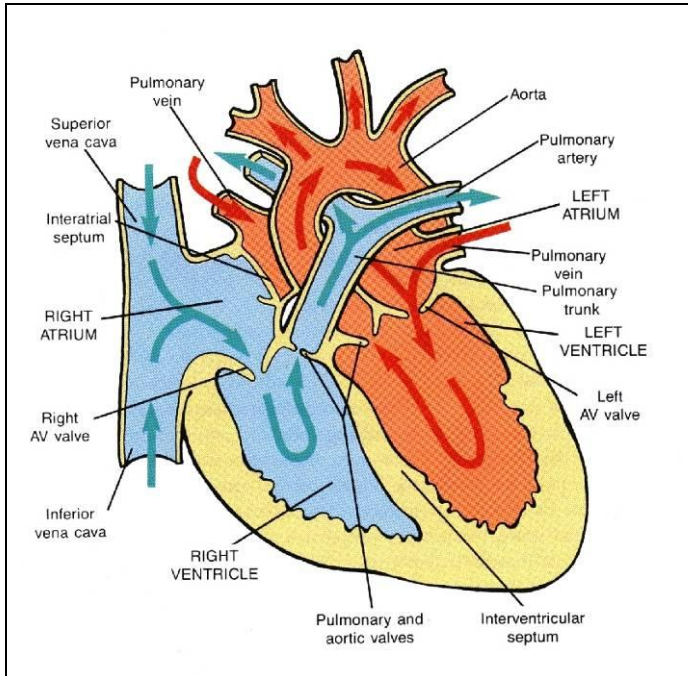

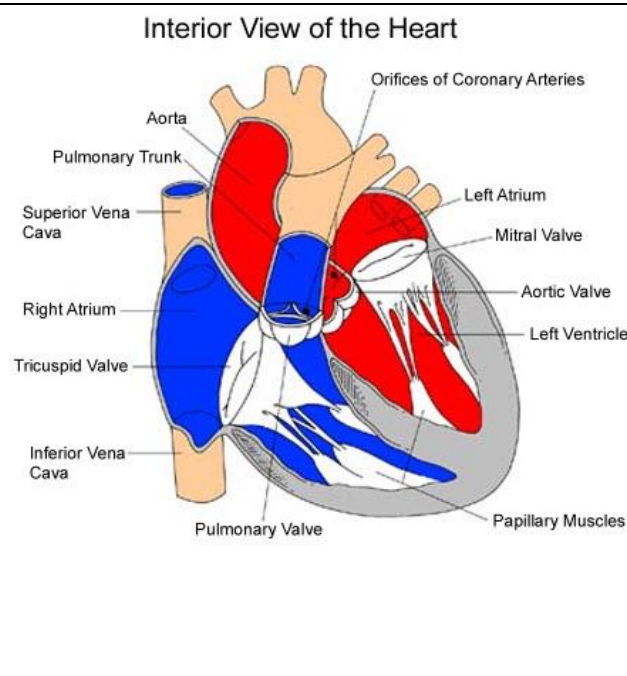

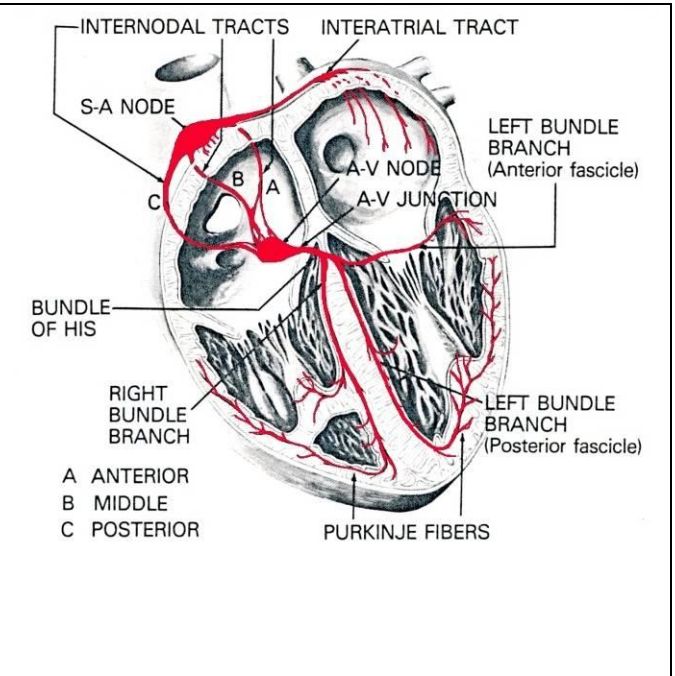

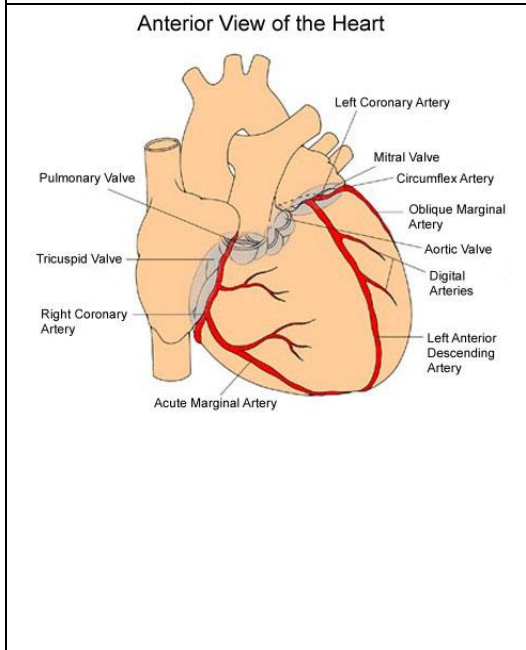

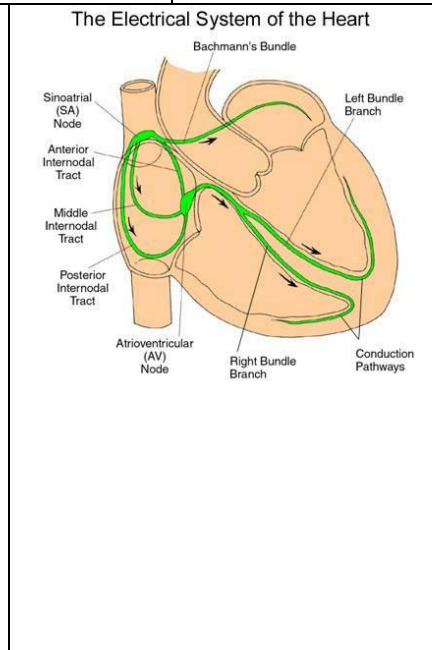

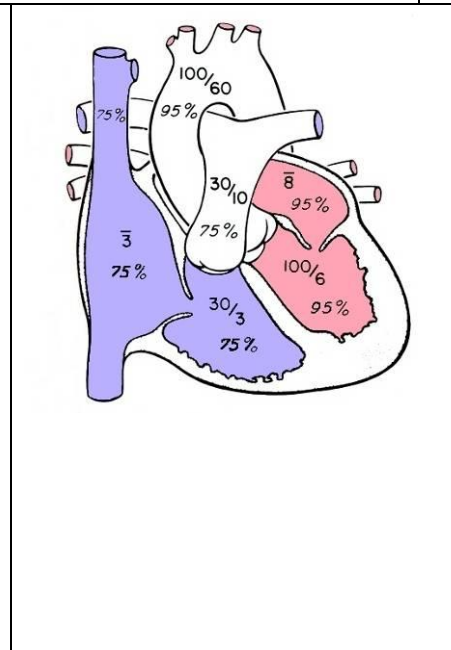

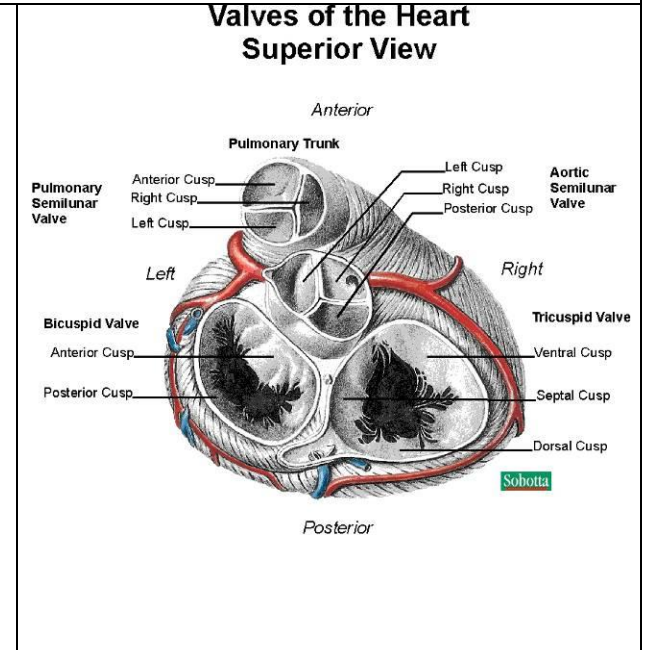

Cardiac Abnormalities A to F



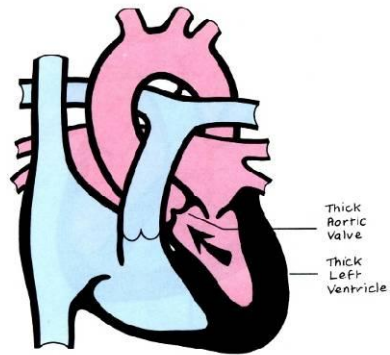

Aortic Valve Stenosis



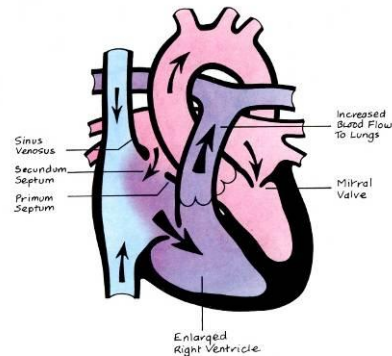

Atrial Septal Defect (secundum)



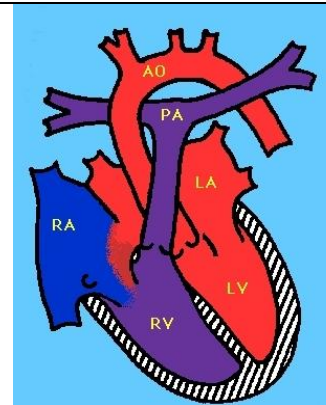

Atrial Septal Defect (primum)



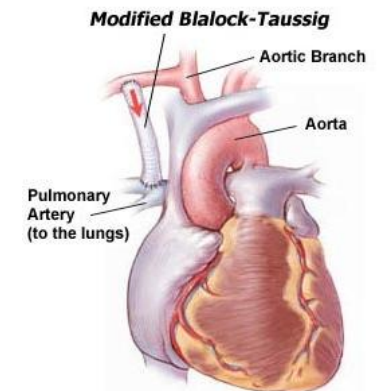

Blalock Taussig (B.T.) Shunt



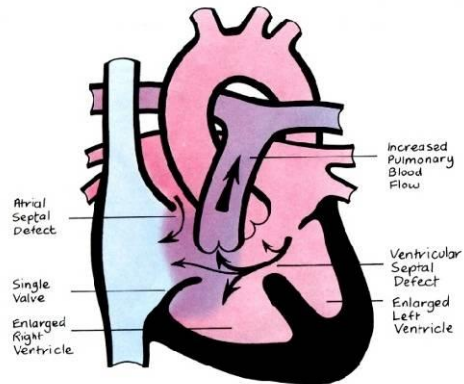

Complete Atrio-Ventricular Septal Defect



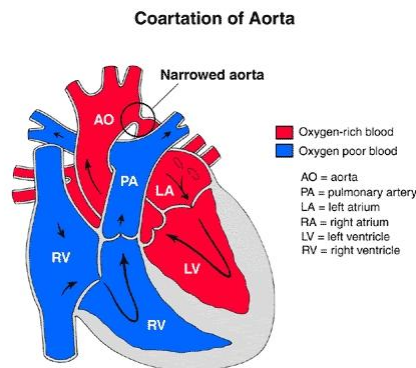

Coarctation of Aorta



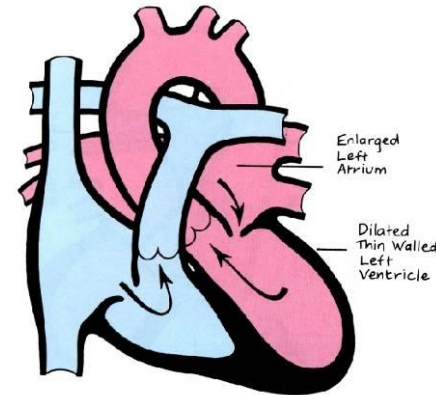

Dilated Cardiomyopathy



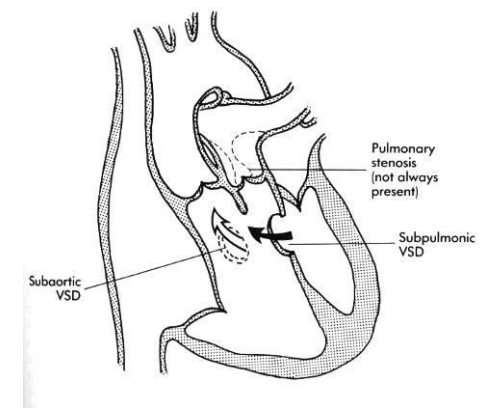

Double Inlet Right Ventricle



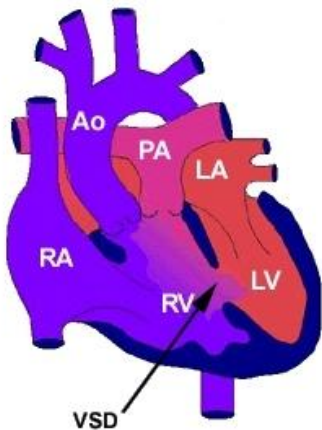

Double Outlet Right Ventricle



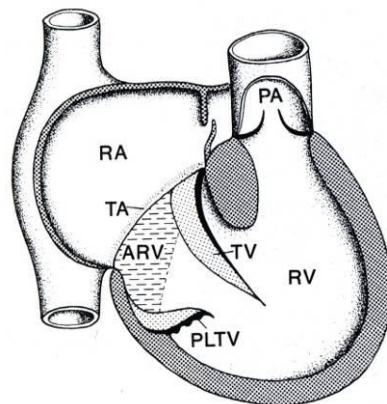

Ebstein's Anomaly

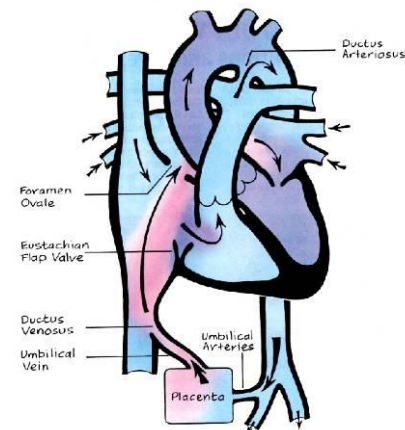

Foetal Circulation

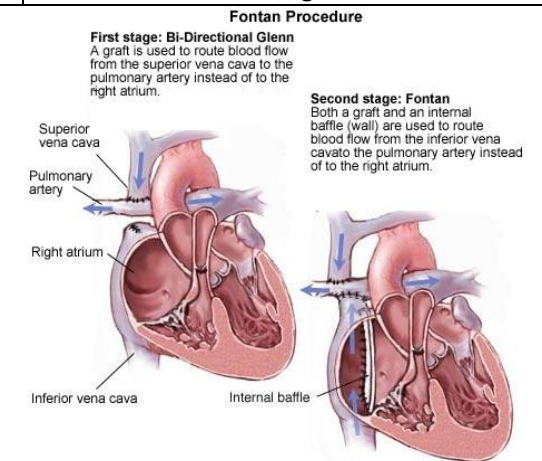

Fontan

Cardiac Abnormalities F to R



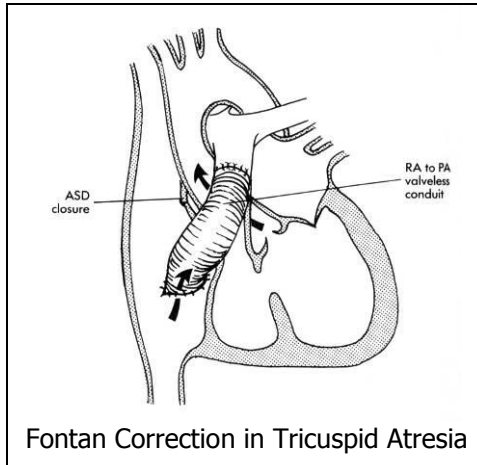

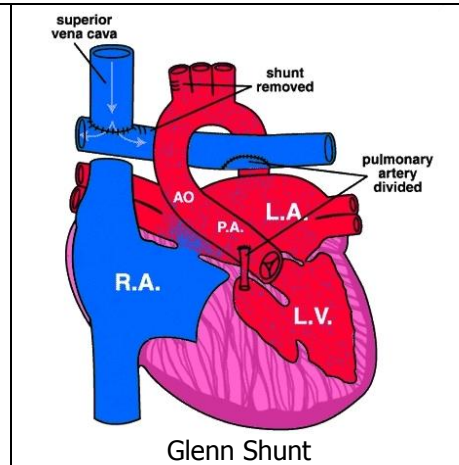

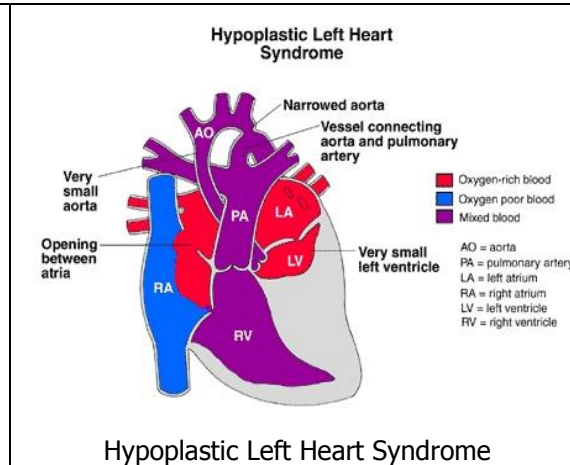

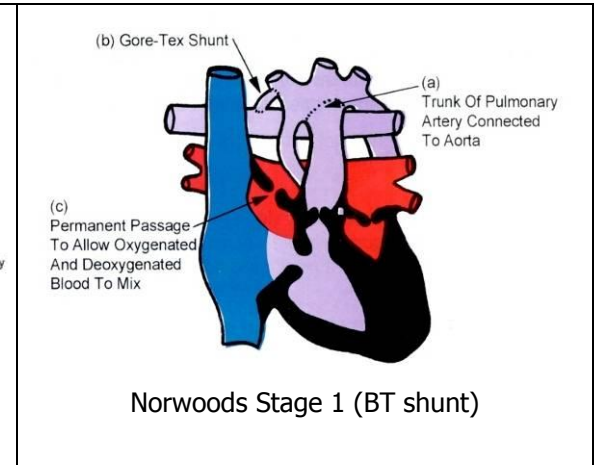

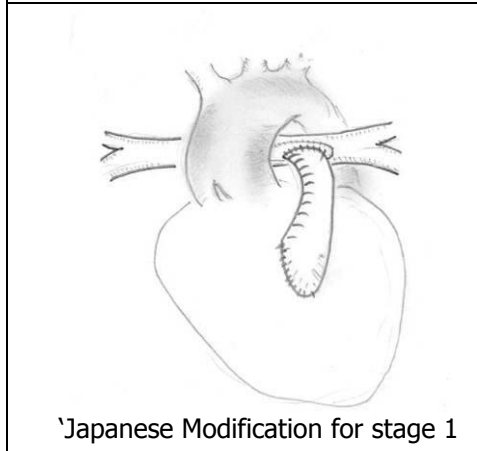

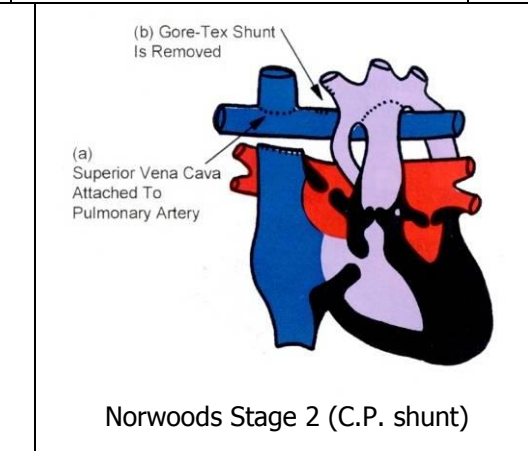

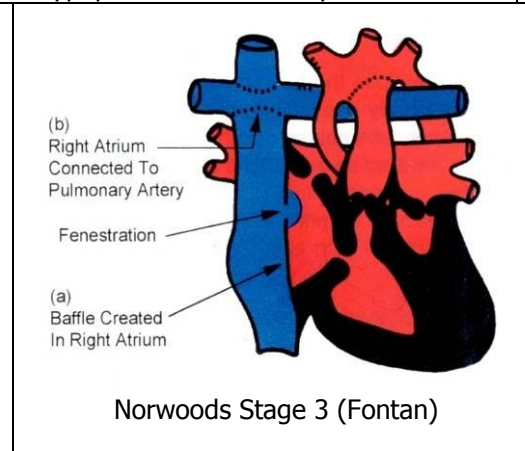

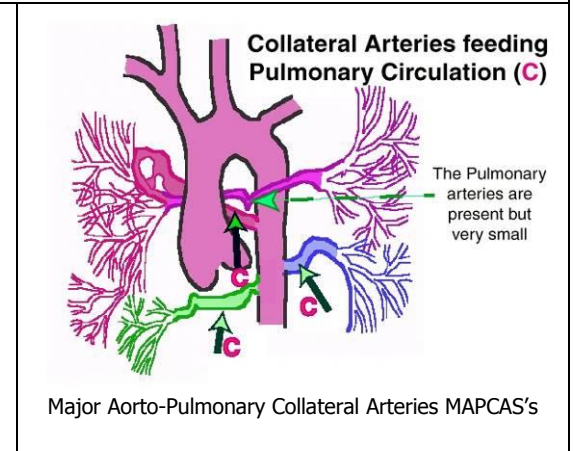

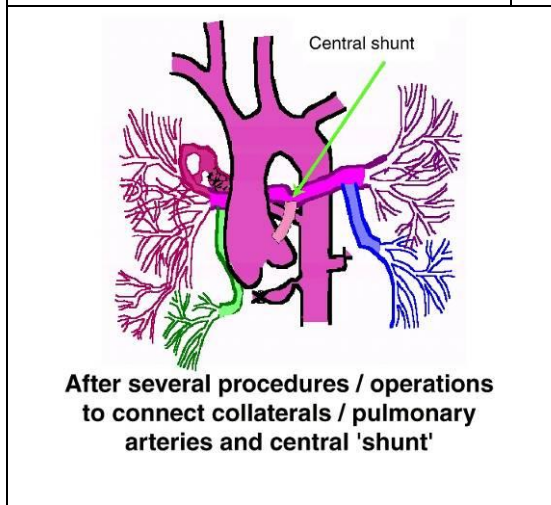

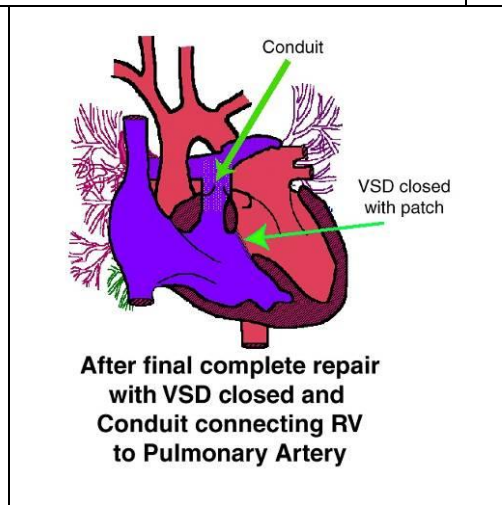

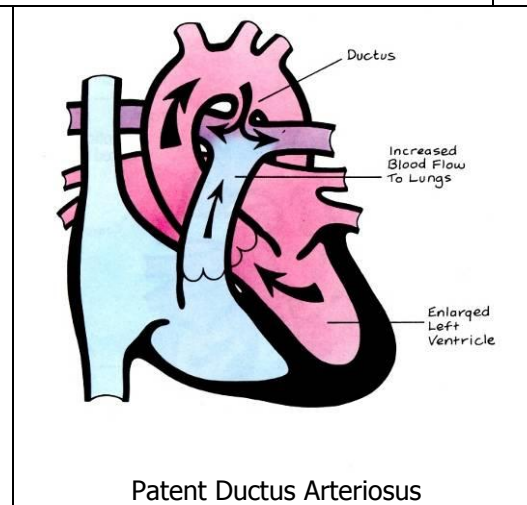

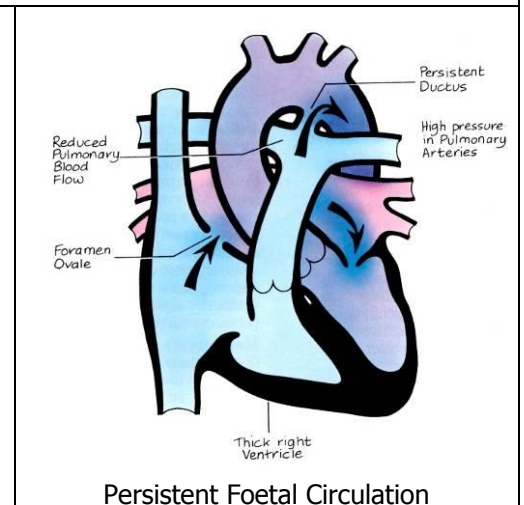

Cardiac Abnormalities R to V



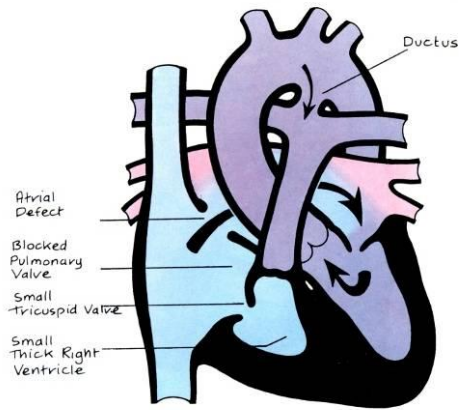

Pulmonary atresia (intact vent. septum)



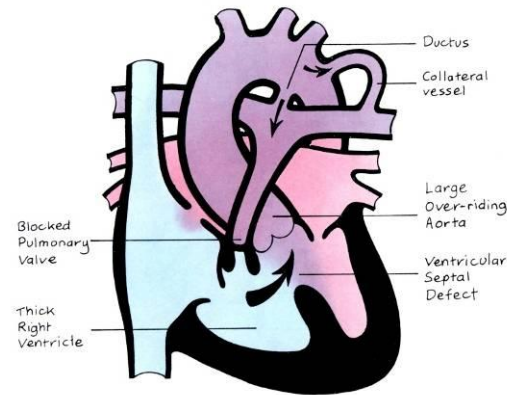

Pulmonary Atresia (with VSD)



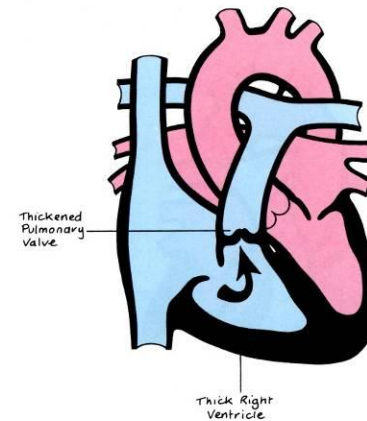

Pulmonary Valve Stenosis



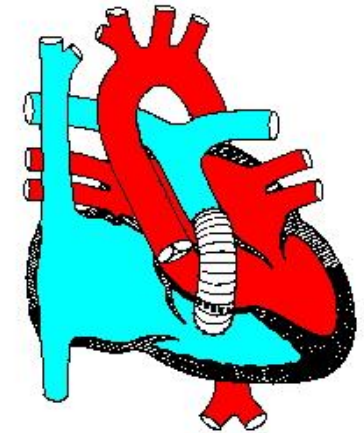

Rastelli



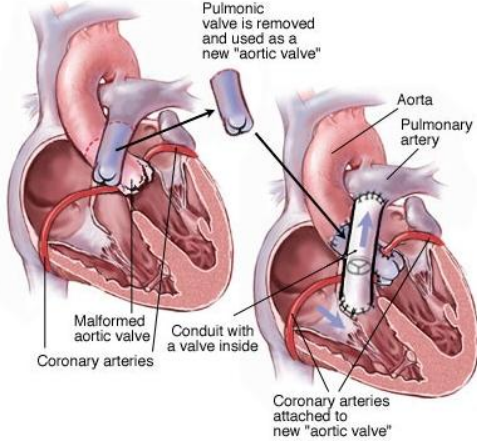

Ross Procedure



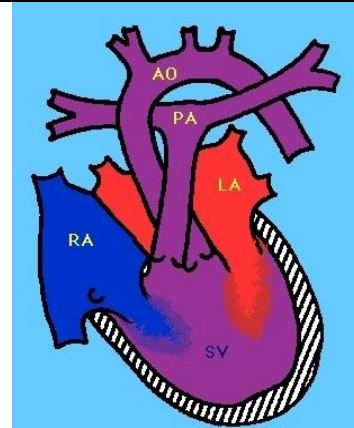

Single Ventricle



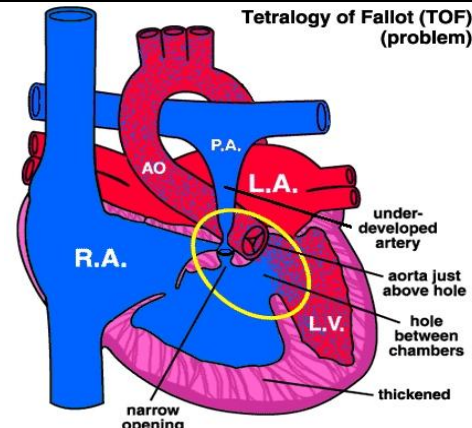

Tetralogy of Fallot



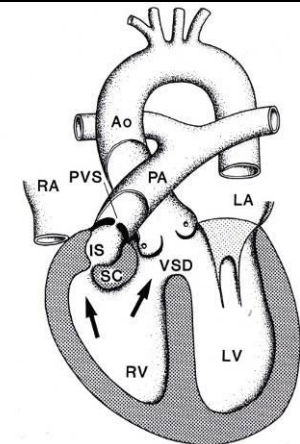

Tetralogy of Fallot



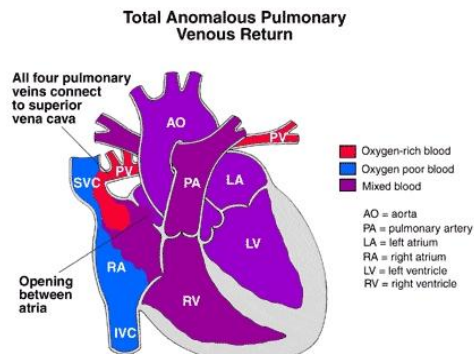

Total Anomalous Pulmonary Venous Return



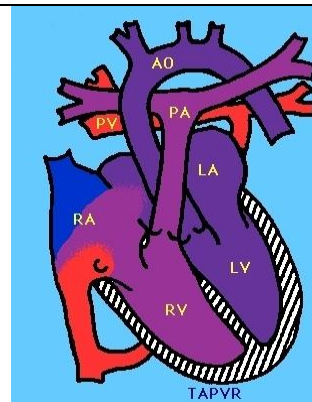

T.A.P.V.D. (Infradiaphragmatic)



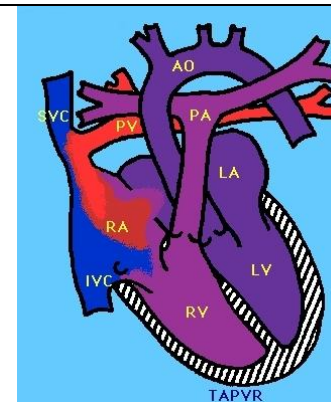

T.A.P.V.D. (supradiaphragmatic)



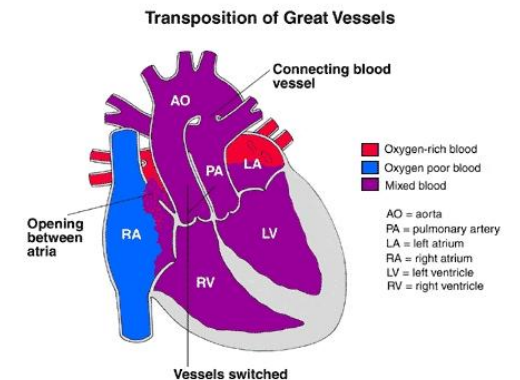

Transposition of Great Arteries

